4/17 E FIG. 19/-2

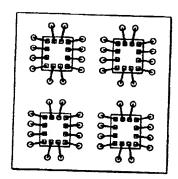

FIG. 1G-2

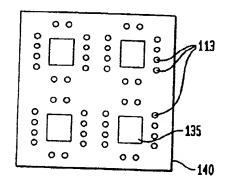

FIG. 2F



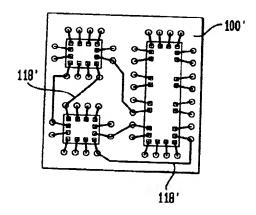

ECT-MANDOS
PNINTS
TU SITUM
CIPALLET

FIG. 15

.53

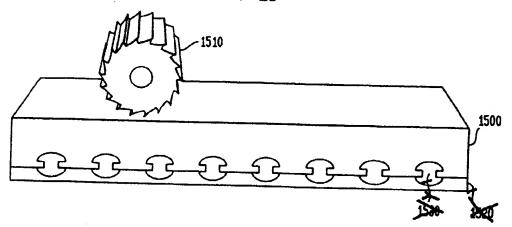

FIG. 16



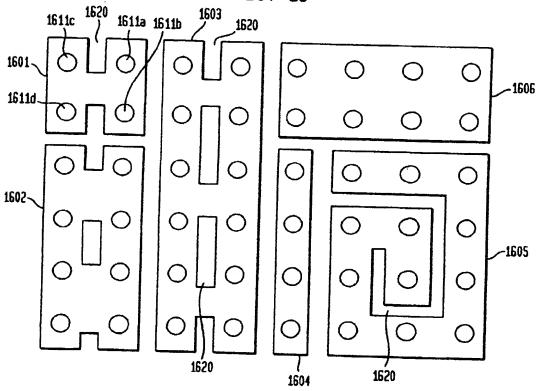

Bratish of the COSC